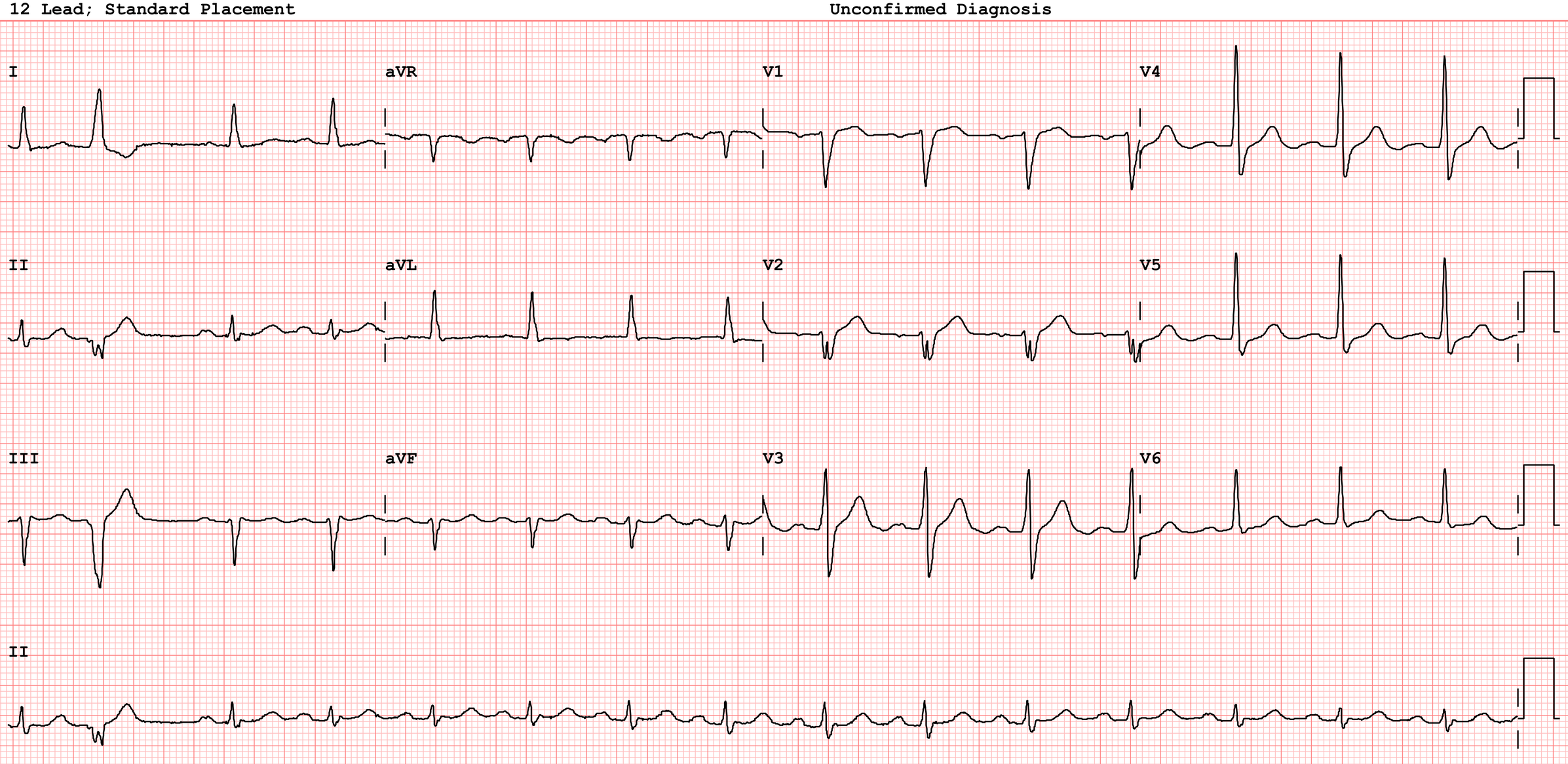
KAKIRALA RAMARAO 05/10/2020 16:00:22

75 Years Male SRINIVASA HEART CENTRE,HNK,WGL.

Rate	90	. SINUS RHYTHM.....normal P axis, V-rate 50- 99
RR	667	. VENTRICULAR PREMATURE COMPLEX.....V complex w/ short R-R interval
PR	198	. NONSPECIFIC INTRAVENTRICULAR CONDUCTION DELAY.....QRSd >115mS, not LBBB/RBBB
QRSD	117	. MINIMAL ST ELEVATION, ANTERIOR LEADS.....ST >0.10mV, V1-V4
QT	383	. BASELINE WANDER IN LEAD(S) V6
QTcB	469	
QTcF	438	
--AXIS--		
P	66	
QRS	-19	
T	63	

- ABNORMAL ECG -

12 Lead; Standard Placement Unconfirmed Diagnosis



Device: Speed: 25 mm/sec Limb: 10 mm/mV Chest: 10.0 mm/mV F 60~ 0.15-150 Hz 100B CL P?